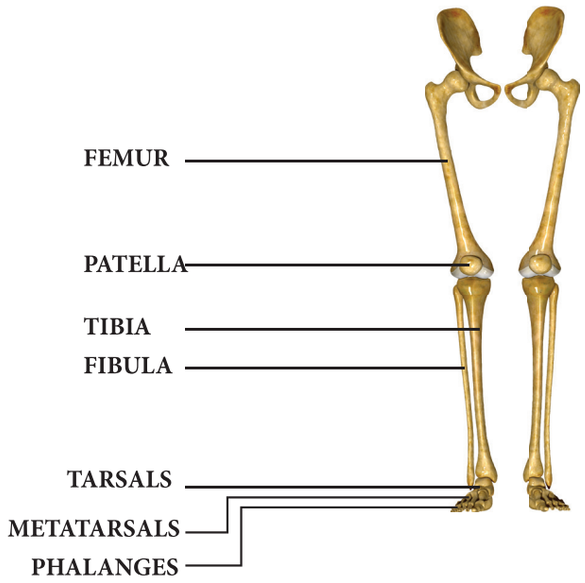
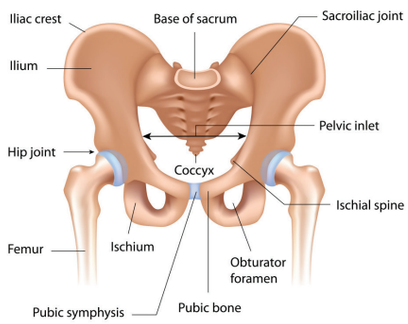
7.9 LOWER LIMB BONES

Each lower limb consists of thirty one (31) bones.



The Pelvic Girdle



Innominate bone – 1	It is otherwise called as hip bone. Irregular flat bone, which has 3 parts, Ilium, ischium and pubis
Femur bone – 1	It is the largest and strongest bone in the body. Otherwise called as thighbone.
Patella 1 [knee cap]	It is the small bone at the front of the knee joint.

Tibia – 1	It is the long bone on the inner side of the lower leg.
Fibula – 1	Fibula is a long thin bone on the outer side of the leg.
Tarsal bones – 7	Tarsal bones of the ankle are seven short bones. The largest is the heel bone – calcanium
Meta tarsal bones – 5	They are 5 long bones in front of the feet. They support the toes.
Phalanges [toe bones] – 14	Fourteen in number. Two in the big toe and three in each of the other toes.

Nursing-Voc_Practical_Unit 7.indd 297 23-02-2019 3.19.13 PM